

Anders Frid, MD, PhD, T.I.T.AN Athens

C Healthwise, Incorporated

Injection Technique: What Do We Know and What Do We Want to Know?

- What about insulin absorption? Are modern insulin analogues different from human insulins regarding absorption?
- In what tissue do we want to deposit insulin?
- What technique do we use to achieve that?
- Are different needle lengths suitable for different patient groups?

Injection Technique: What Do We Know and What Do We Want to Know?

- What about insulin absorption? Are modern insulin analogues different from human insulins regarding absorption?
- In what tissue do we want to deposit insulin?
- What technique do we use to achieve that?
- Are different needle lengths suitable for different patient groups?

Christian Binder 1969:

 Soluble ¹³¹I-insulin (pig, U40) is absorbed faster from the abdomen compared to thigh with buttock in between.

C. Binder: Absorption of injected insulin. Thesis, Copenhagen 1969

% Residual activity

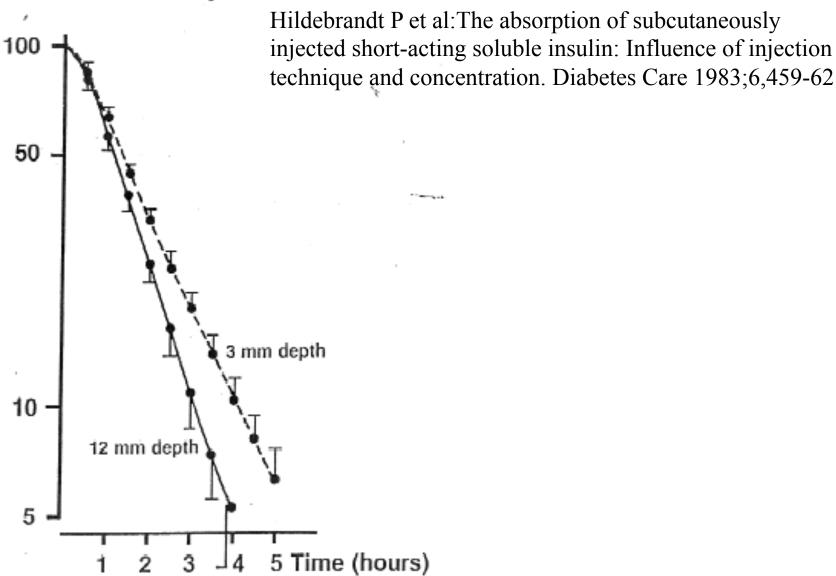

FIG. 1. Effect of injection depth on the disappearance of ^{125}I -labeled insulin (Actrapid) from subcutaneous injection sites. (---) 3 mm depth; (---) 12 mm depth. P < 0.05 after the first hour. N = 6.

NPH insulin

 Henriksen et al: Absorption of NPH (isophane) insulin in resting diabetic patients: evidence for subcutaneous injection in the thigh as the preferred site.

<u>Diabet Med</u>. 1991 Jun;8(5):453-7.

Effect of intramuscular injection, regular human insulin

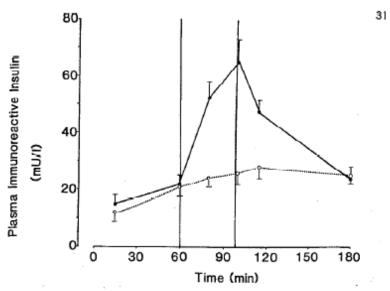

Fig 10. Plasma immunoreactive insulin following injection of ¹²⁵I-labelled soluble insulin (Actrapid H 40II; 10II) in muscle (solid line) and fat (dashed line) tissue in 10 IDDM patients. Bicycle exercise is indicated between bars.

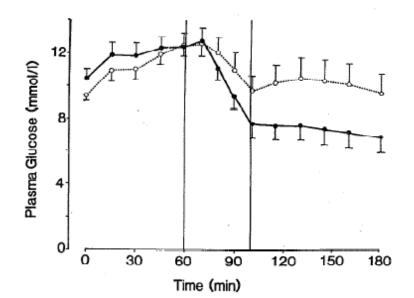

Diabetes Care. 1990 May;13(5): 473-7

CT of thigh, normal-weight adult male

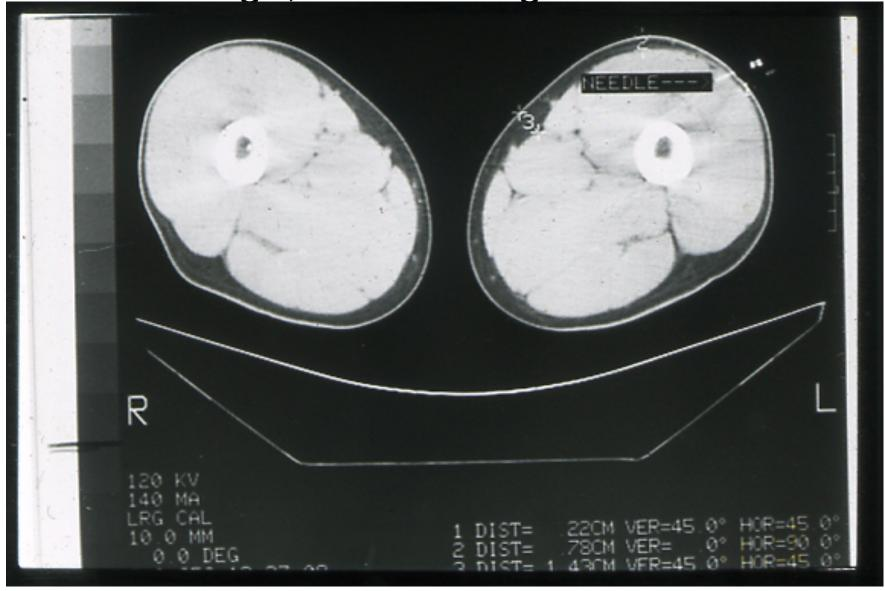

CT, abdominal area, female with DM2, BMI 28.0

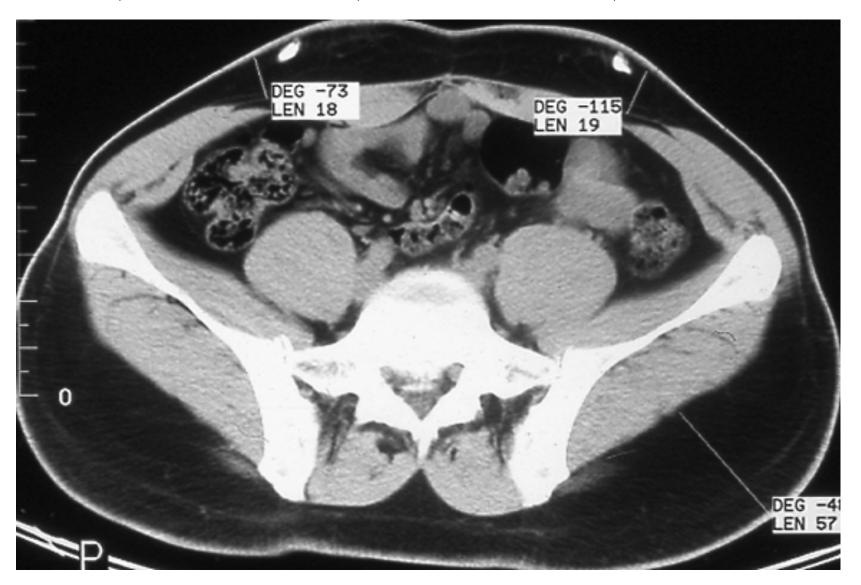

Some Observations of Human Fat Tissue Distribution

Adult females

- Many have less than 8 mm of fat tissue laterally in the thigh
- All have more than 12 mm of fat tissue in the gluteal area
- Some may have less than 5 mm of fat tissue laterally in the abdominal area

Adult males

- A majority have less than 5 mm of fat tissue laterally in the thigh
- All have more than 12 mm of fat tissue in the gluteal area
- Many have less than 5 mm of fat tissue laterally in the abdominal area

Absorption of Rapid-Acting Insulin Analogs

- No statistically significant difference between abdomen and thigh in time-to-peak
- Peak is somewhat lower and effect more protracted in thigh
- No statistically significant difference in insulin absorption between fat and muscle tissue; however, only studied in resting muscle
- There is a 100-fold increase in blood flow in the working muscle!
- International consensus is still to recommend subcutaneous (sc), ie, intralipomatous injection

Absorption of insulin ¹²⁵I-Lantus after injection in arm, thigh and abdominal area

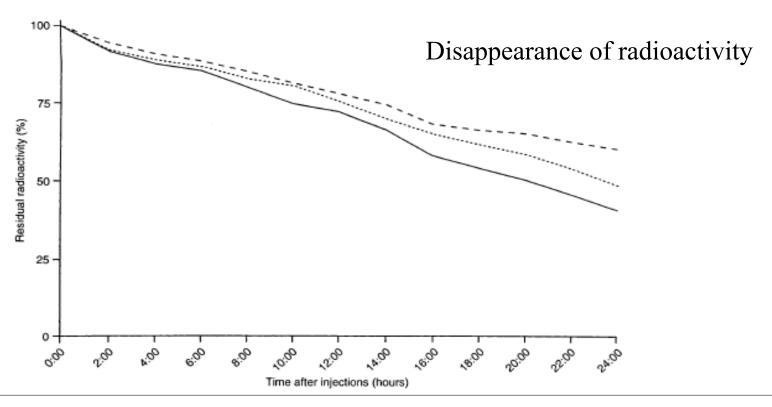

- = arm
- = thigh
- ----- = abdomen Owens et al, Diabetes Care 23;6,June 2000

Levemir thigh – abdomen - arm

Mean Profiles of Insulin Detemir by S.C. Injection Site

Mean

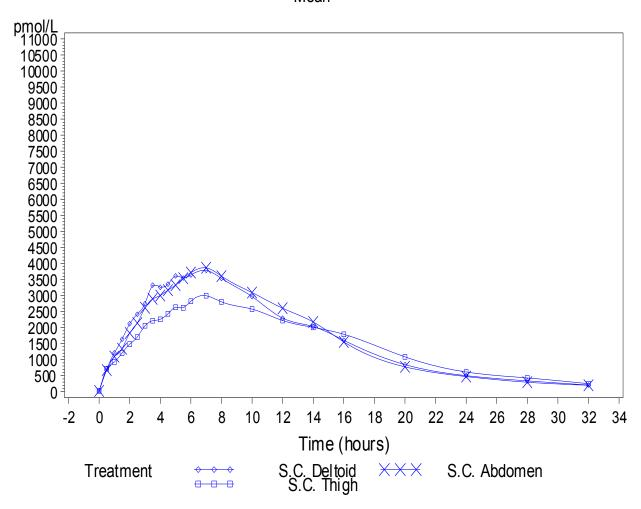

S.C. - Subcutaneous
Spadille Sweden (fig01 2 1.sas/fig01 2 1.cgm)23APR02

Insulin Levemir, sc and im injection

Mean Profiles per Adm. Route

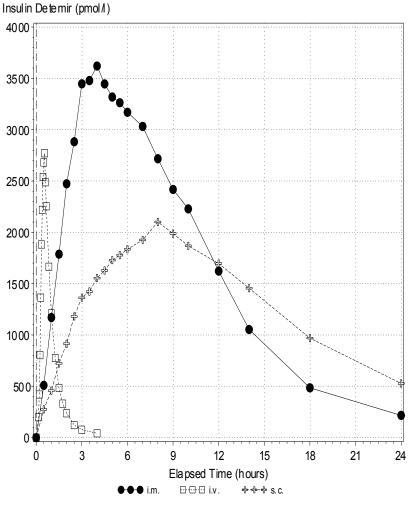

Trial ID.: NN3041320

Spadille ApS (08FEB02)

Each mean profile based on data from 16 subjects Note that at least two measurements must be available to calculate a mean concentration of Insulin Determir. Thus at time points where there is one or no valid measurem ents no markings occur on the figure e.g. at time points later than 240 minutes for the i.v. adm. route

IDMI

Early hypoglycaemia after accidental intramuscular injection of insulin glargine

B. Karges, B. O. Boehm* and W. Karges*

Diabetic Medicine 2005;22:1444-45

What Insulins at What Injection Site?

- All insulins should normally be given sc
- Soluble human insulins in the abdominal area
- NPH-insulins in the thigh or gluteal area
- Rapid-acting insulin analogs in the abdomen, may be given elsewere
- Insulin glargine in abdomen, thigh, or gluteal area (no studies), strictly sc
- Insulin Detemir in the thigh (or gluteal area, no studies), strictly sc
- Premix insulins abdominal area in the morning; thigh or gluteal area in the afternoon/evening

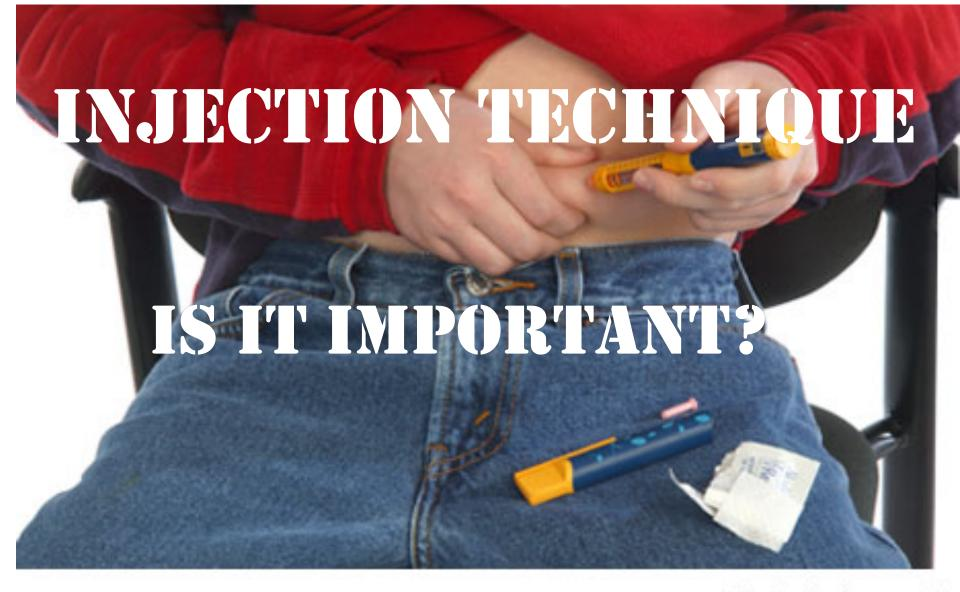

Anders Frid, MD, PhD, T.I.T.A.N. Athens 11-12 sep 2009 Healthwise, Incorporated

OF COURSE IT IS!

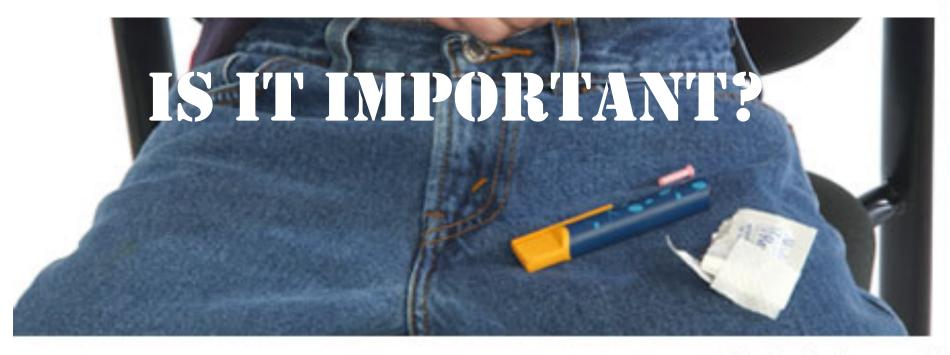

Anders Frid, MD, PhD, T.I.T.A.N. Athens 11-12 sep 2009 Healthwise, Incorporated